# Anterior View

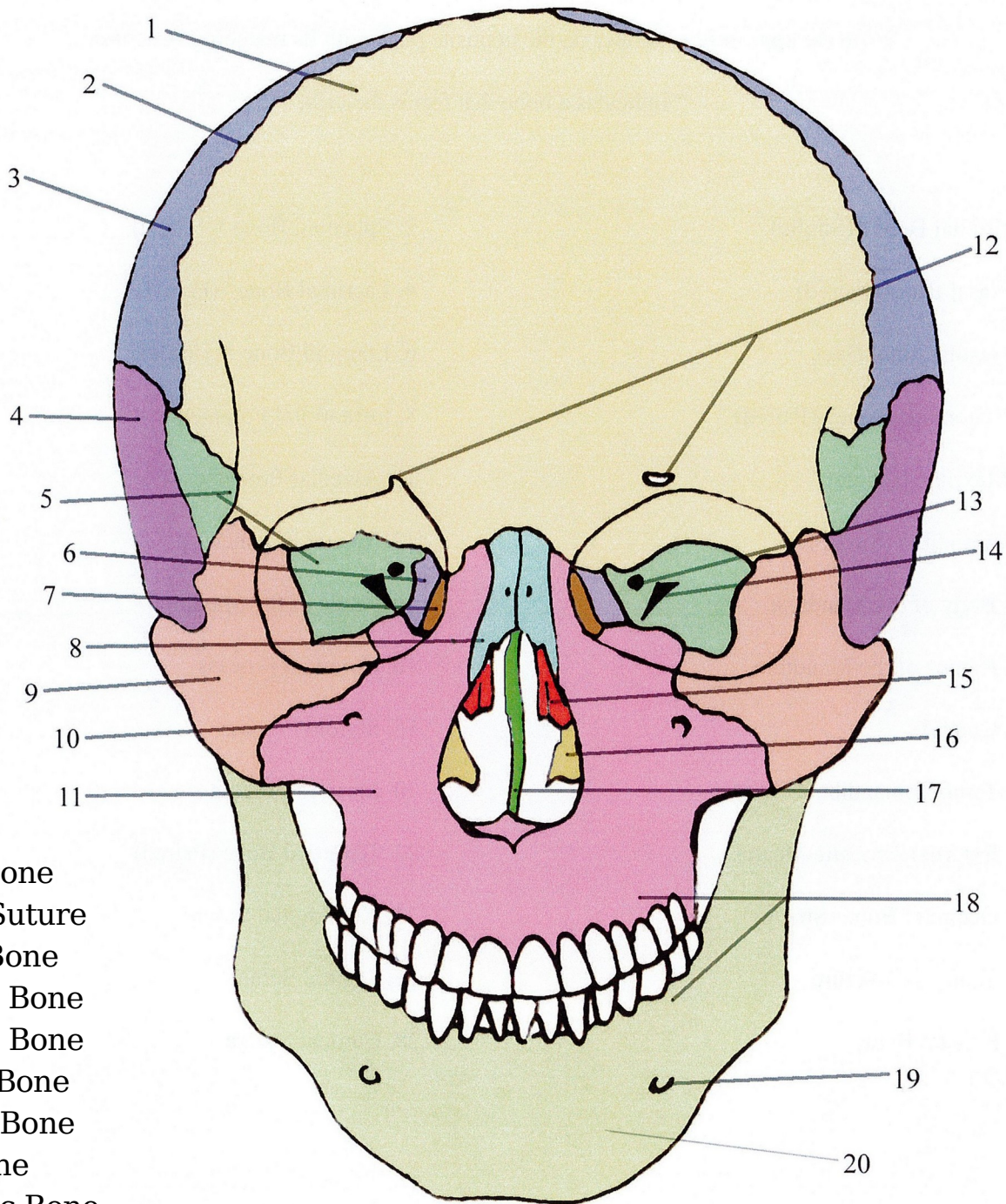

- 22. Supraorbital Ridge
- 23. Front Sinuses
- 24. Perpendicular Plate
- 25. Superior Nasal Conchae
- 26. Floor of the Orbit (Maxilla)
- 27. Maxillary Sinuses
- 28. Canine Eminence
- 29. Zygomatic Process (Maxilla)
- 30. Mandibular Symphysis
- 31. Genial Tubercles
- 32. Retromolar Triangle
- 33. Lingula
- 34. Sublingual Fossa

35. Mylohyoid Groove



# Lateral View

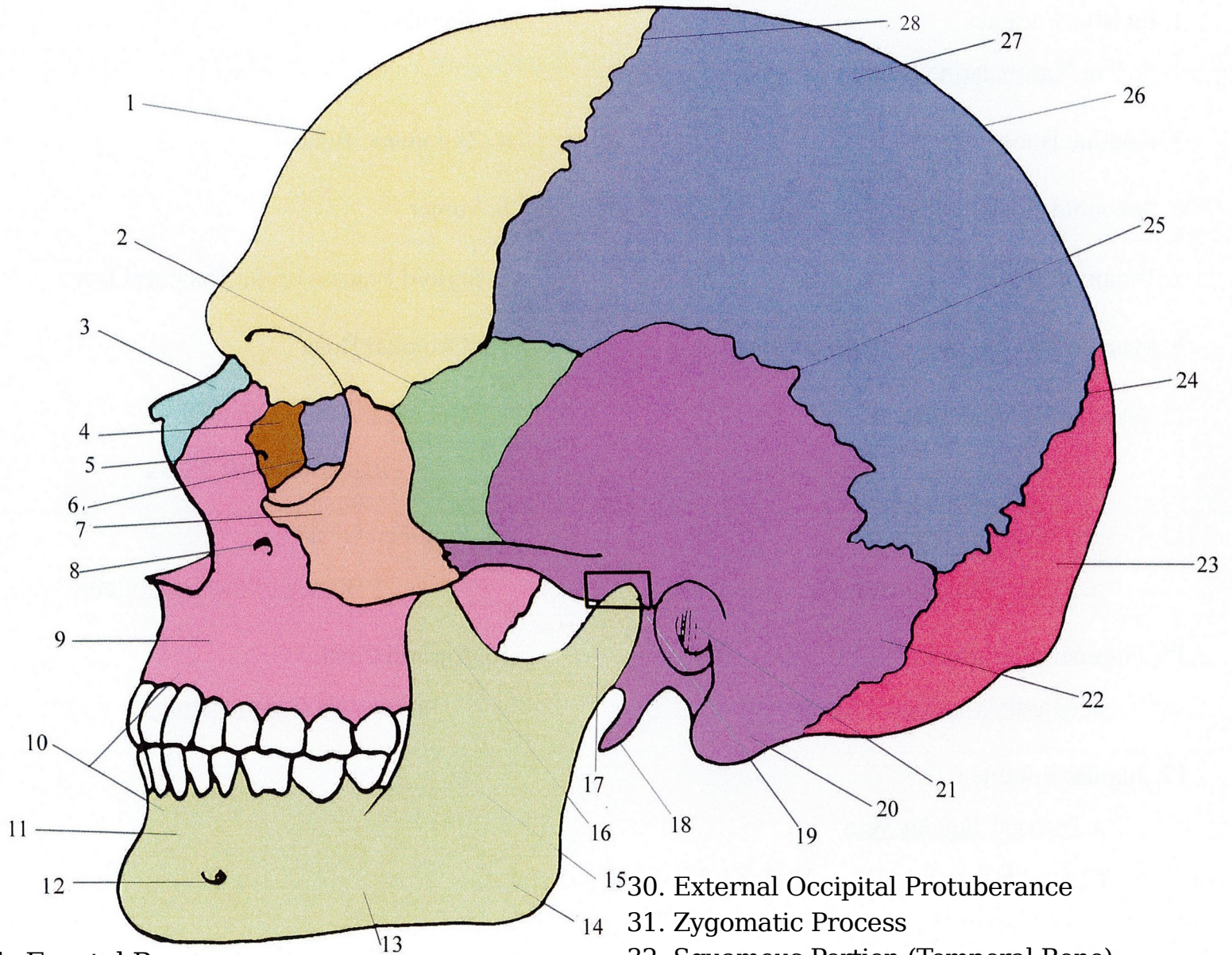

1. Frontal Bone
2. Sphenoid Bone
3. Nasal Bone
4. Lacrimal Bone
5. Nasolacrimal Duct
6. Ethmoid Bone
7. Zygomatic Bone
8. Infraorbital Foramen
9. Maxilla
10. Alveolar Process
11. Mandible
12. Mental Foramen
13. Mandibular Body
14. Mandibular Angle
15. Ramus
16. Coronoid Process
17. Mandibular Condyle
18. Styloid Process
19. TMJ
20. Mastoid Process
21. External Acoustic Meatus
22. Temporal Bone
23. Occipital Bone
24. Lambdoid Suture
25. Squamosal Suture
26. Sagittal Suture
27. Parietal Bone
28. Coronal Suture
29. Coronoid Notch

30. External Occipital Protuberance
31. Zygomatic Process
32. Squamous Portion (Temporal Bone)
33. Petrous Portion (Temporal Bone)
34. Tympanic Portion (Temporal Bone)
35. Mandibular Fossa
36. Articular Eminence
37. Postglenoid Process
38. Orbital Plate
39. Frontal Process (Zygomatic Bone)
40. Temporal Process (Zygomatic Bone)
41. Maxillary Process (Zygomatic Bone)
42. Mental Protuberance
43. External Oblique Line
44. Mandibular Notch
45. Mylohyoid Line
46. Submandibular Fossa &



# Inferior View



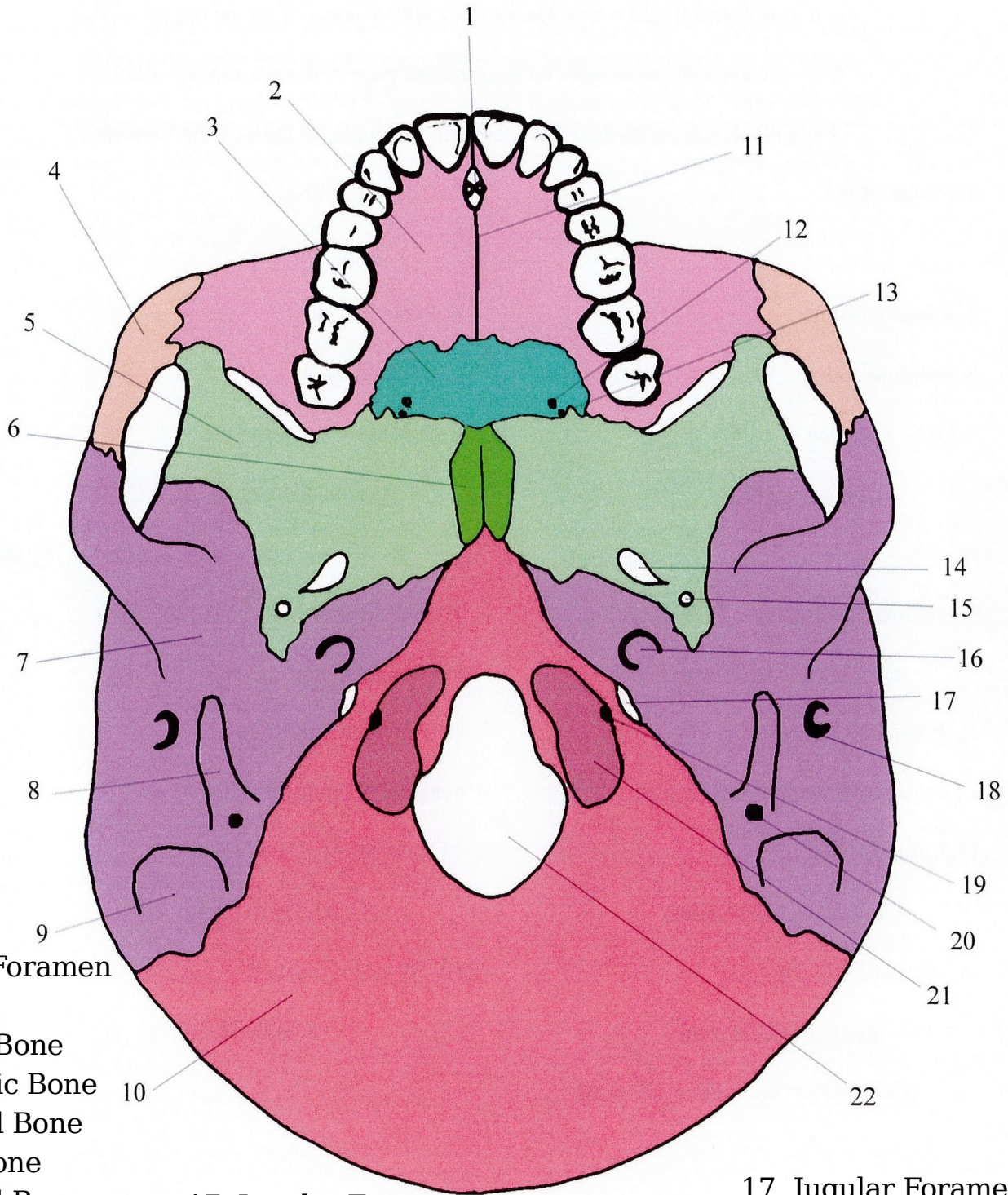

1. Incisive Foramen
2. Maxilla
3. Palatine Bone
4. Zygomatic Bone
5. Sphenoid Bone
6. Vomer Bone
7. Temporal Bone
8. Styloid Process
9. Mastoid Process
10. Occipital Bone
11. Median Palatine Suture
12. Greater Palatine Foramen
13. Lesser Palatine Foramen
14. Foramen Ovale

17. Jugular Foramen
18. External/Internal Acoustic Meatus
19. Hypoglossal Canal
20. Stylomastoid Foramen
21. Occipital Condyle
22. Foramen Magnum
23. Horizontal Plate (Palatine Bone)
24. Median Palatine Suture

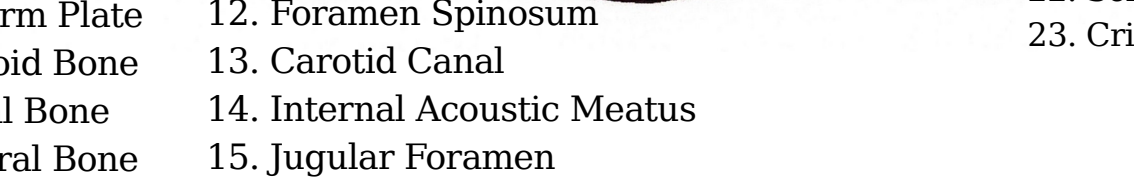
17. Jugular Foramen
18. External/Internal Acoustic Meatus
19. Hypoglossal Canal
20. Stylomastoid Foramen
21. Occipital Condyle
22. Foramen Magnum
23. Horizontal Plate (Palatine Bone)



# Floor of the Cranium

22. Not pictured; houses  
pituitary gland



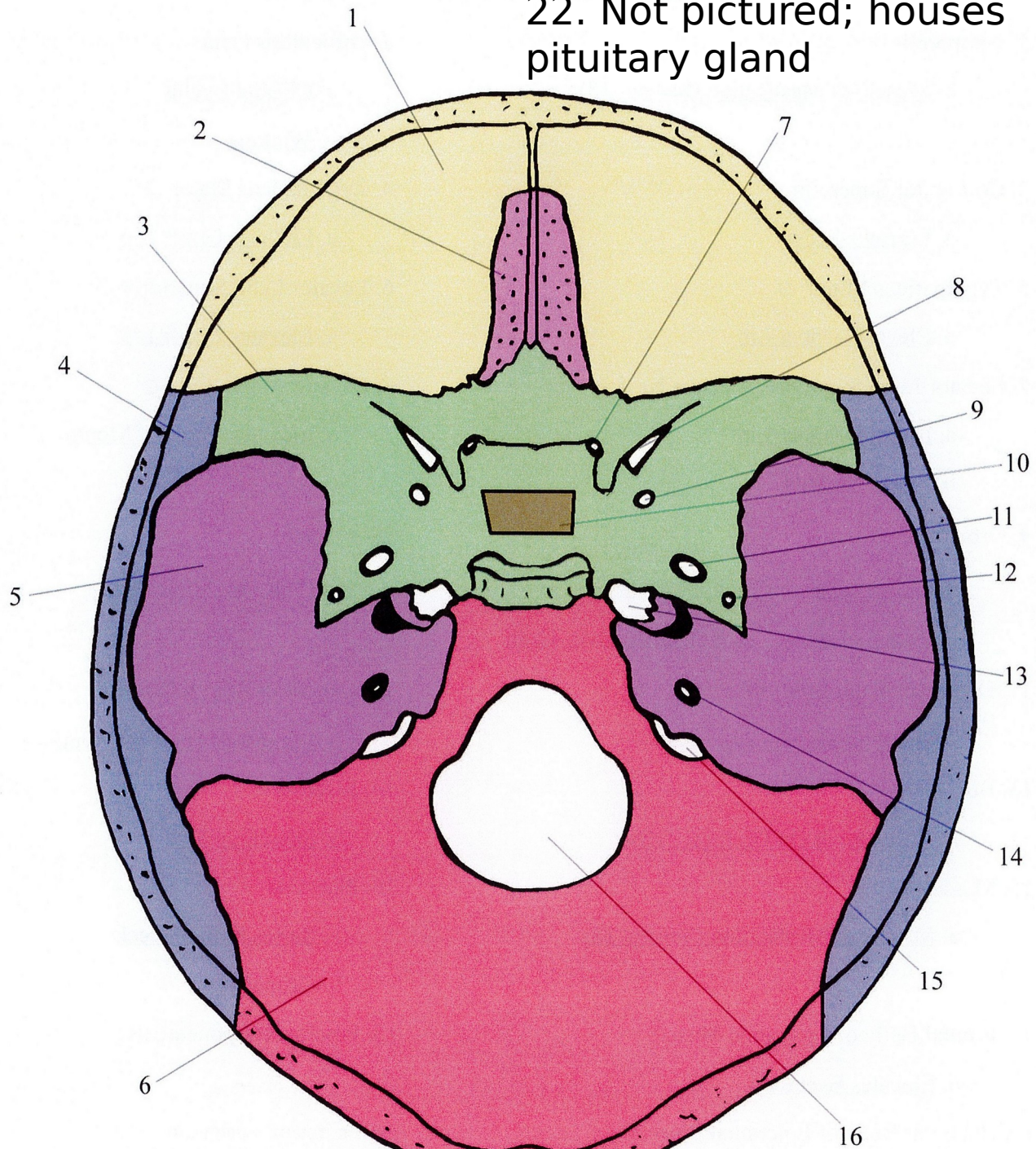

- 
- 10
1. Frontal Bone
  2. Cribriform Plate
  3. Sphenoid Bone
  4. Parietal Bone
  5. Temporal Bone
  6. Occipital Bone
  7. Optic Foramen
  8. Superior Orbital Fissure
  9. Foramen Rotundum
  10. Sella Turcica
  11. Foramen Ovale
  12. Foramen Spinosum
  13. Carotid Canal
  14. Internal Acoustic Meatus
  15. Jugular Foramen
  16. Foramen Magnum
  17. Greater Wing (Sphenoid Bone)
  18. Lesser Wing (Sphenoid Bone)
  19. Lateral Pterygoid Process (not visible but its there ok)
  20. Medial Pterygoid Process
  21. Pterygoid Fossa
  22. Sella Turcica
  23. Crista Galli